PRACTICAL OF NEUROANATOMY

DR. BEDA OLABU

BSc Anat (Hons), MBChB

DEPARTMENT OF HUMAN ANATOMY

UNIVERSITY OF NAIROBI

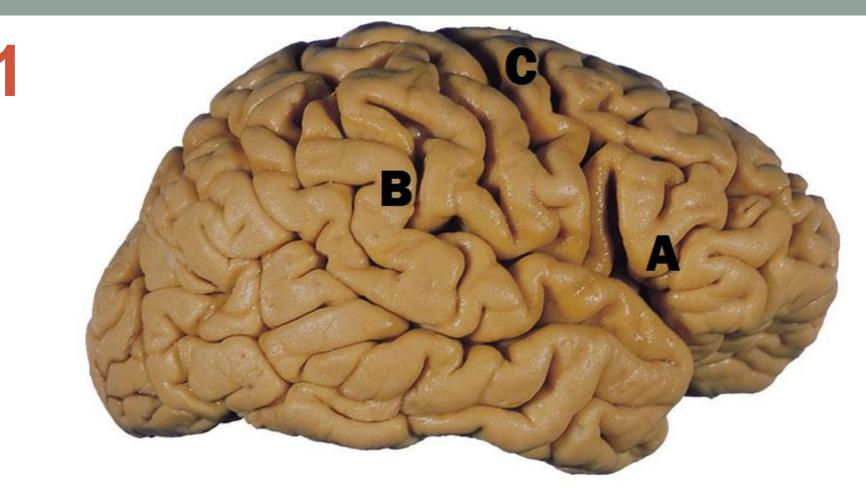

(a)Identify the functional areas A-C

(b)State the blood supply of C

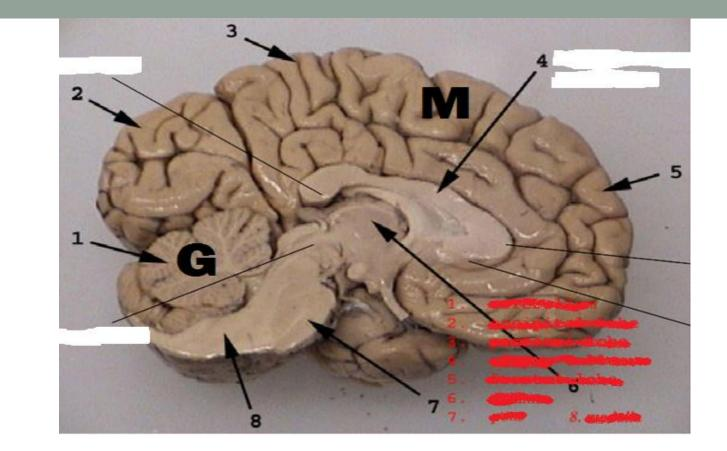

(a)Identify the parts labelled G and M(b)List the clinical features associatedwith lesions of each

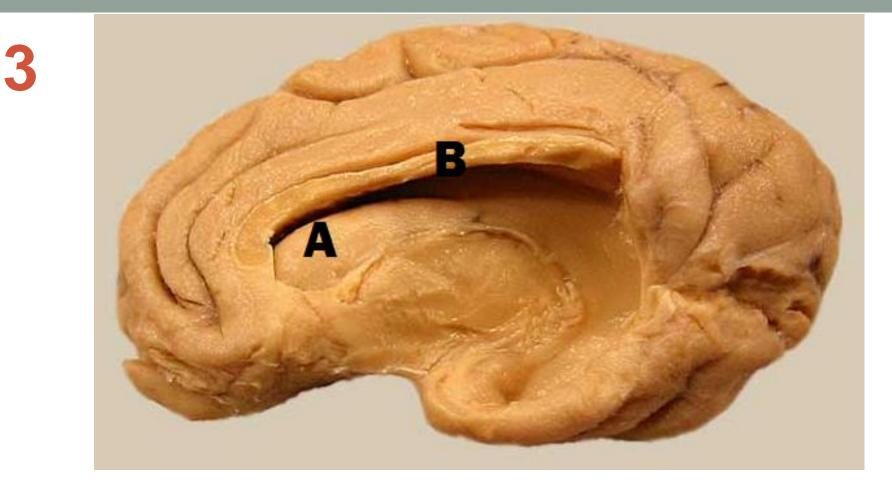

(a)Name the MAIN afferents to A

(b)Name and classify B



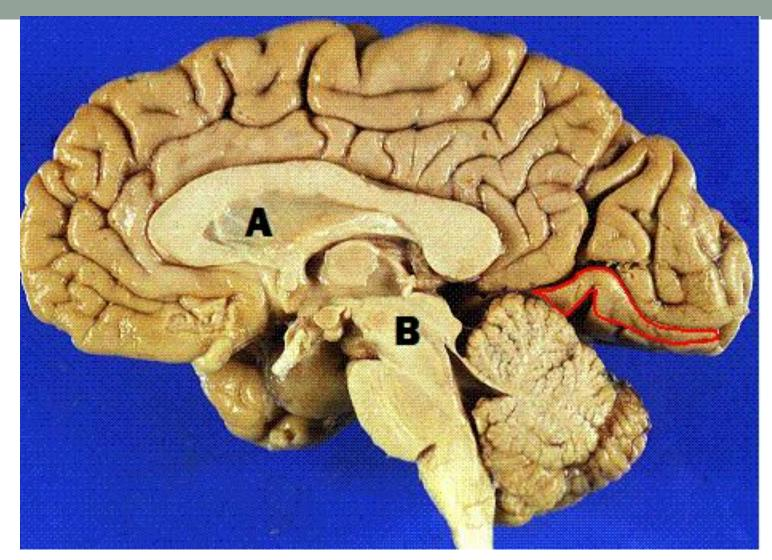

(a)Identify A and B(b)Name the four motor nuclei in B

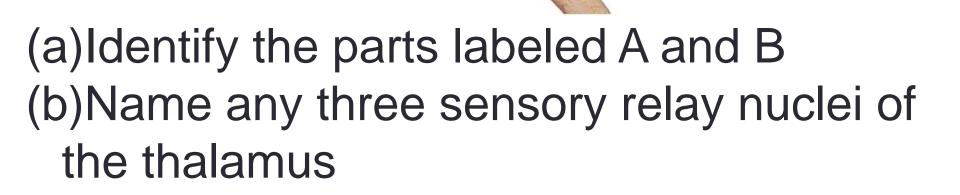

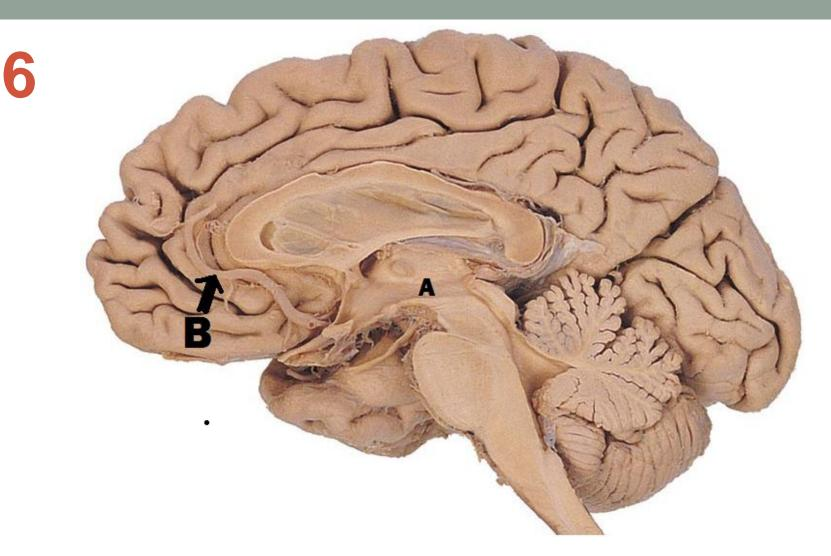

(a) Identify A and state it extents(b) Name the terminal branches of B

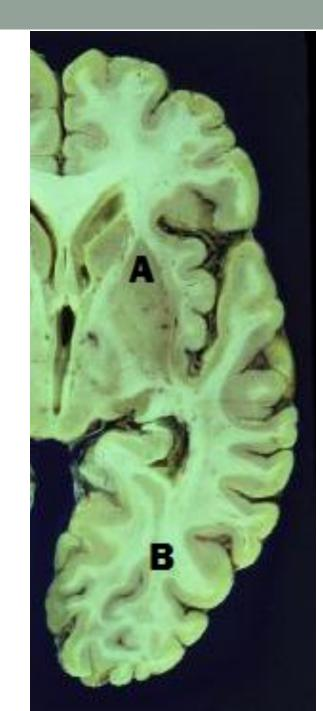

(a)Name the parts labeled A and B

(b)Name the structures which lie on the flow of the body of lateral ventricle



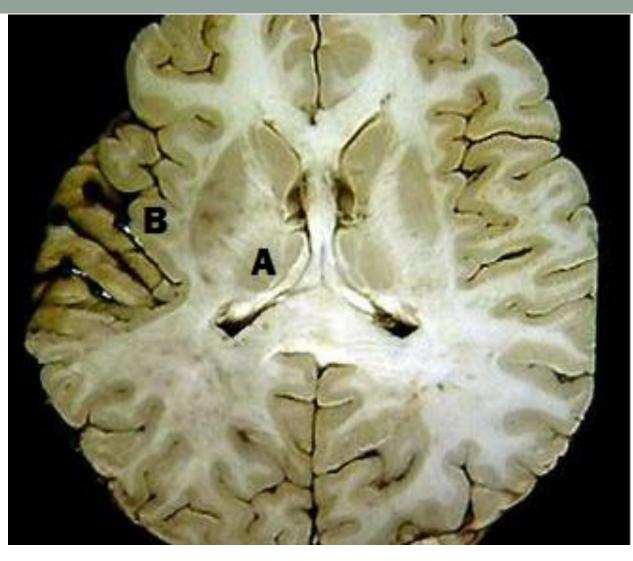

(a)Identify A and B(b)List three functions of A



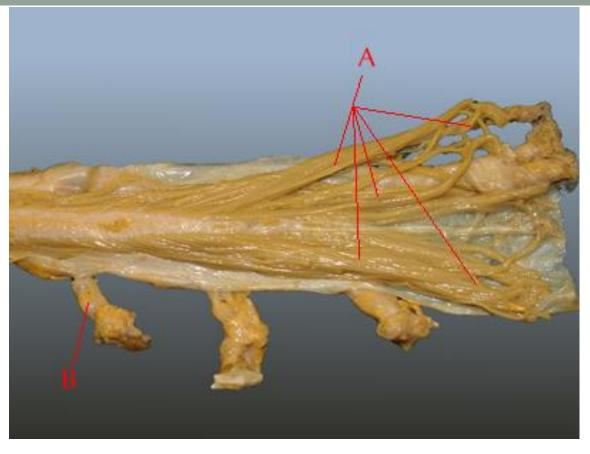

(a)Identify the part of the nervous system labeled A and B

(b)State the usual cord termination in three different stages of development

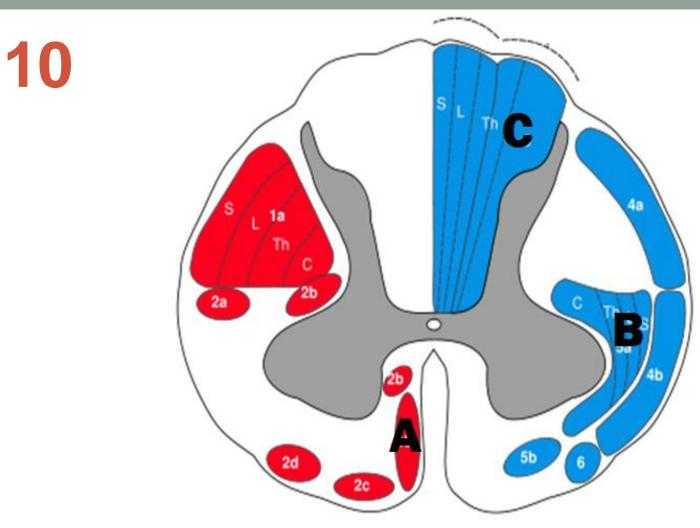

(a)Identify the fibre tracts A-C

(b)List three differences between B and C



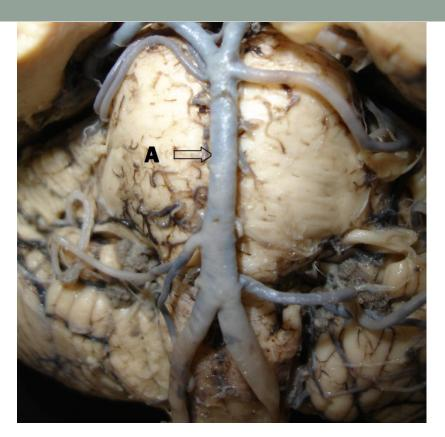

(a)List the branches of A

(b)Name the MAIN structures affected in

medial medullary syndrome

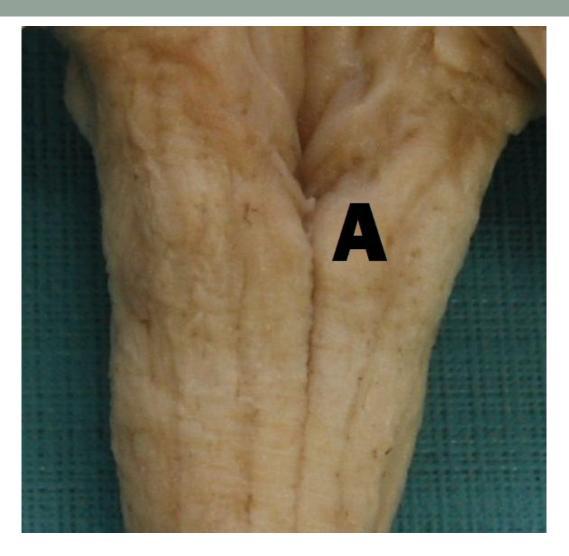

(a)Identify A and name the tract from it(b)Name two parts of the midbrain



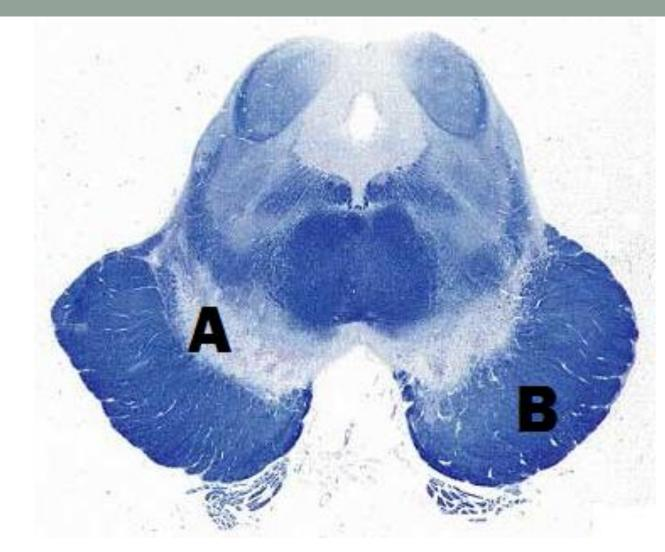

(a)Name the components of A and B(b)Name one clinical significance of A



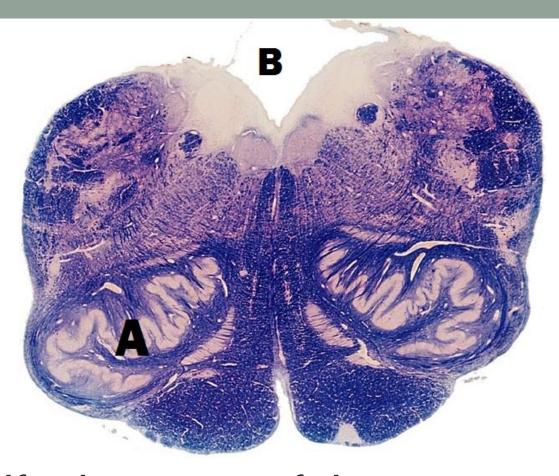

(a)Identify the parts of the nervous system shown(b)State the function of A(c)Identify B



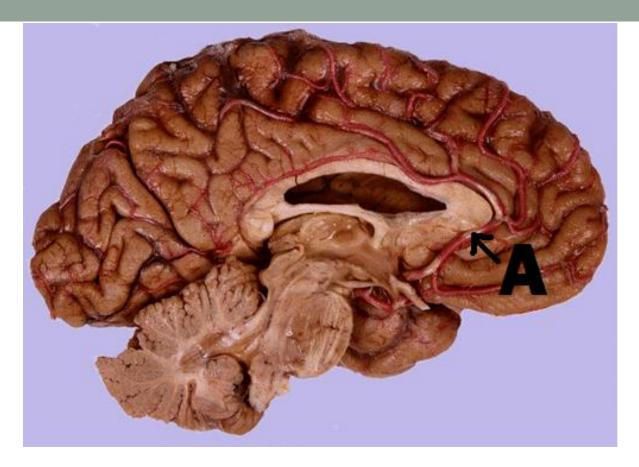

(a)Give four clinical features associated with occlusion of A at the position pointed(b)Name the nuclei of vagus nerve



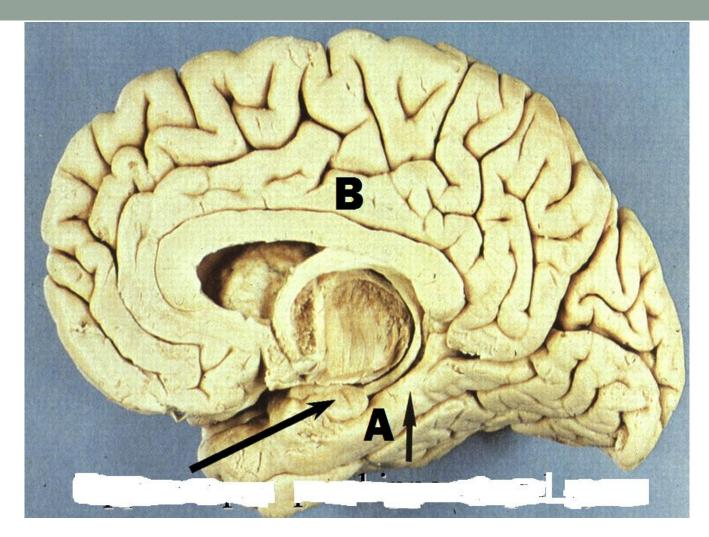

(a) Identify the parts labeled A and B(b) Name the components of hippocampal formation

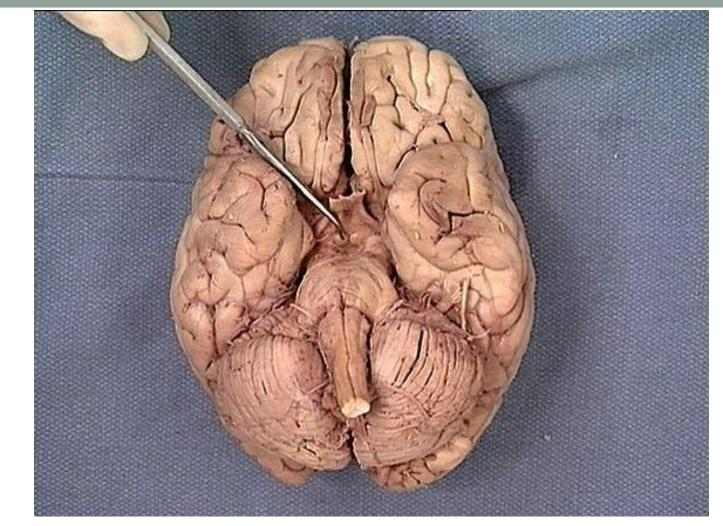

(a)Name two efferents from the part pointed(b)State the functions of the brain stem reticular formation

THE END