CONTRAST MEDIA IN IMAGING AND RELATED ADVERSE EFFECTS

DDIRM

MNW 26/11/15

Definition

- Italian: *contrastare*
- To stand *out against*.
- CM will enhance and/ or outline structures or fluids in the body and;
- *Improve* visibility or make the invisible visible
- Legally contrast medium is a registered pharmaceutical drug.

Contrast agents cont.

Types

 Several types of contrast media are in use in medical imaging and they can roughly be classified based on the imaging modalities where they are used.

General physical properties of contrast media

- Non-toxic
- Provide adequate contrast in the area of interest e.g. dense in aortography but dilute in choledochography
- Have suitable viscosity especially in intravascular contrast
- Suitable persistence e.g. contrast introduced into the lymphatic system
- Must have miscibility or immiscibility as needed e.g. in renal cyst puncture, myodil vs iopamidol

IMAGING MODALITIES

- 1. X-Ray Imaging
- 2. CAT or CT Scans
- 3. Ultrasound Imaging
- 4. Magnetic Resonance Imaging
- 5. Scintigraphy (Radionucleotides)

CONTRAST AGENTS

- Most common contrast agents in use are based on X-ray in its quality of <u>attenuation</u> (radio contrast agents)
- and Magnetic resonance signal enhancement, based on body water content.

Radiographic Contrast : Influenced by

- Radiation Quality (KVP)
- Film Contrast
- Radiographic object (Patient)
 - patients body consists of:-

water, fat, muscle, bone.

 each of these has a specific density, governed by the relative Atomic No.
 of its elements.

KEY DENSITIES IN THE HUMAN BODY

- 1 Air/Lung
- 2 Fat (layer between soft tissues, below skin.)
- 3 Soft tissue
- 4 Bones.
- The greatest contrast is found in areas of greatest difference in density of adjacent structures (**AIR/BONE**).

Human Body Tissue relative Densities

• Substance Atomic # Density (kg/m3)

- Fat 6.3 910
 Soft Tissue 7.4 1000
 Water 7.6 1000
 Muscle 7.6 1000
- Bone 13.8 1850

DENSITIES ON A CHEST X-RAY

FEMALE

MALE

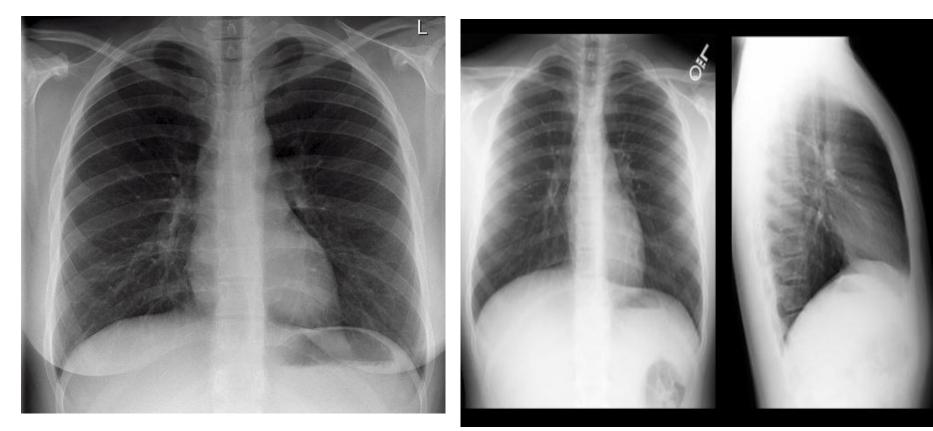

Radio Contrast Material

• Contrast Agent Atomic # Density (kg/m3)

• Air ----- 7.6 1.3

• Iodine----- 53 4930

• Barium-----56 3500

X-ATTENUATION

- *X-rays* are *attenuated* as they pass through matter.
- That is, the intensity of an *X-ray* beam decreases the farther it penetrates into matter.
- Basically, each interaction of an X-ray photon with an atom of the material removes an X-ray from the beam, decreasing its intensity.

X-ray Imaging

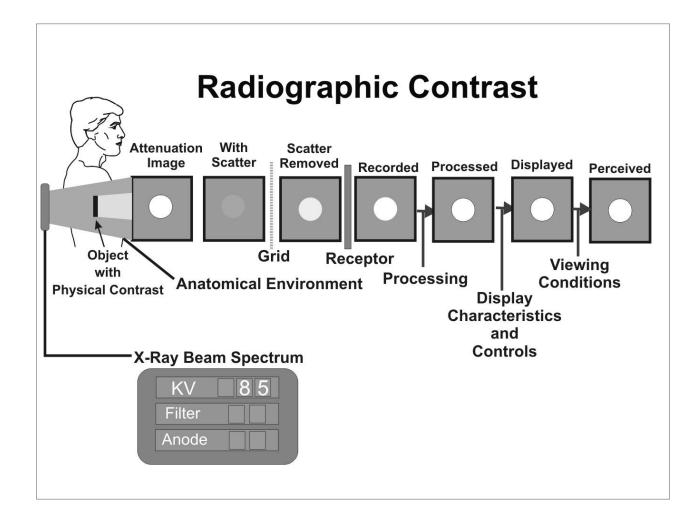

X-ray attenuation

- The <u>Radiocontrast agent</u>:-
- <u>lodine</u> and <u>barium</u> are the most common types of contrast medium for enhancing x-ray-based imaging methods.
- Various sorts of iodinated contrast media exist, with variations occurring between the <u>osmolarity</u>, viscosity and absolute iodine content of different media. These can be ionic or non ionic.
- The lodine element is usually bound to the stable benzene element, an hydrocarbon (C6H6).

RADIO CONTRAST AGENTS

- RCA ARE EITHER INTRAVEOUS OR ORAL
- Intravenous Agents
 - Are usually iodine based
 - Eliminated from the body mainly by the kidneys.
 - Travel through the blood vessels, to all organs and body tissues
- Oral Agents
 - Most common are Barium Sulphate and Gastrograffin administered in a milk shake type formula
- Rectal Agents
 - Used in imaging the lower gastrointestinal tract including the large intestine

RADIO CONTRAST AGENTS

BARUIM Z# 56

NON WATER SOLUABLE

- GI TRACT ONLY INGESTED OR RECTALLY
- KVP 90 120*

<u>IODINE</u> Z# 53

- WATER SOLUABLE
- POWDER
- LIQUID
- INTRAVENOUS OR
- Intrathecal
- GI TRACT
- Also OIL based
- KVP BELOW 90

Water- soluble contrast media

• Properties:-

- Very hydrophilic
- Low lipid solubility
- Low binding affinities for protein, receptors or membranes
- Molecular weights < 2000; 600-800 for monomers
- Good distribution/ bio-availability on intravascular injection
- Do not enter blood or tissue cells
- Rapid excretion with > 90% renal excretion within 12 hours
- Minimal pharmacological action

ICM

- They can be Monomers or Dimers (based on the lodine carrier benzene ring)
- Non-ionic <u>dimers</u> are favored for their low osmolarity and toxicity, but have a correspondingly higher price attached to their use.

THE BEZENZE RING

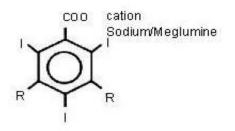

lonic monomer 3 iodine atoms : 2 particles, Ratio : 1.5

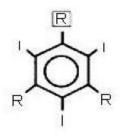

Non-Ionic monomer 3 iodine atoms: 1 particle, Ratio: 3.0

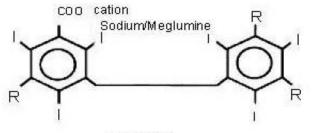

Ionic dimer 6 iodine atoms: 2 particles, Ratio: 3.0

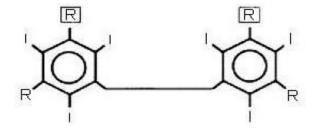

Non-Ionic dimer 6 iodine atoms : 1 particles, Ratio : 6.0

е

IVC AGENTS / MEDIA

- All intravascular iodinated contrast agents are based on a tri-iodinated benzene ring.
- Three primary forms exist:
 - High-osmolar contrast media (HOCM)
 These are the oldest agents.
 - They are relatively inexpensive, but their utility is limited.
 - They are monomers (single benzene ring) that ionize in solution with a valence of -1.
 - Their cation is either sodium or meglumine.

LOW OMOLAR CONTRAST MEDIA (LOCM)

- A major advance was the development of non ionic compounds.
 - They are monomers that dissolve in water but do not dissociate. Hence, with fewer particles in solution, they are designated low-osmolar contrast media.

ISO- OSMOLAR CONTRAST MEDIA

- The most recent class of agents are dimers they consist of a molecule with two benzene rings (each with 3 iodine atoms) that do not dissociate in water (nonionic).
- These compounds are designated iso-osmolar contrast media (IOCM).

1- lodine based contrast; classification

- Depending on chemical properties:-
 - Water-soluble or lipid-soluble
 - Ionic or non-ionic
 - High osmolar/ low osmolar
 - Monomer or dimer
 - For ionic water-soluble contrast can be salts of sodium, meglumine or both
- Method of administration
 - Oral
 - Intravascular

NON SOLUBLE RCA

- Barium Sulfate is the sulfate salt of <u>barium</u>, an alkaline, divalent metal.
- Barium sulfate is quite insoluble in <u>water</u>, and is used as a radiopaque agent to diagnose gastrointestinal medical conditions.
- Barium sulfate is taken by mouth or given rectally.

PATIENT PREPARATION

- To enhance imaging patients are given laxatives, enemas, or suppositories, to clean the GIT.
- NPO for a minimum of 6-5hrs.
- Radio CMA include:-
 - Barium (Ba)
 - Barium Sulphate (BaSO₄)
 - Iodine (I) Intravenous
 - Gastrograffin (water soluble GIT CM)
- These agents all work in the same way but vary in function by how they are administered and how they are removed from the body

Other drugs used in imaging.

Glucagon

- Ordinarily used to treat hypoglycemia Causes relaxation of the smooth muscles of the GI tract
 - Useful as a diagnostic aid in examinations of the GI tract because it slows peristalsis and prevents cramping. Preferred over atropine because of lower incidence of side effects. Preferred over atropine because of lower
 - incidence of side effects.

IMAGES WITH CONTRAST

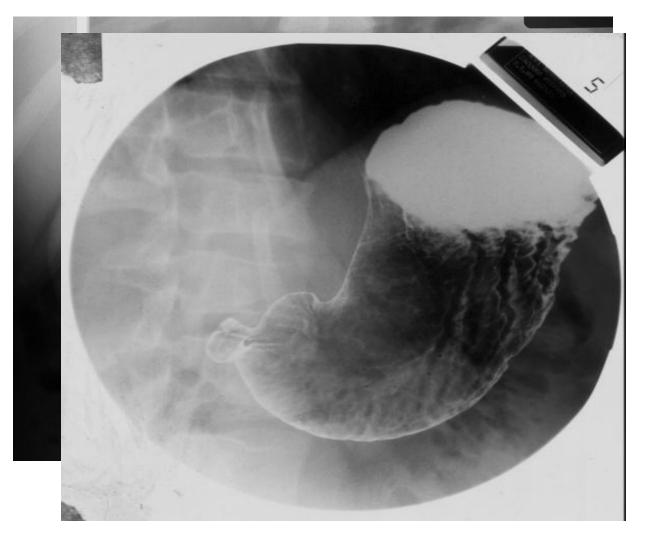

RCA-Facts to remember

- Osmolality is dependent on the number and not size of particles in solution
- Radiographic contrast is dependent on the iodine concentration of the solution and therefore the number of iodine particles per molecule and the concentration of the molecules in solution
- Non-ionic contrast does not dissociate in solution and can be used for myelography/ radiculography
- Low osmolality reduces;
 - pain on intra-arterial injections
 - adverse reactions

ULTRASOUND

- The most underdeveloped of the 5areas(S₅)
- Used in imaging solid or water filled organs, including the liver, spleen, kidney, heart, blood vessels, the Gall Bladder, urinary bladder, and the uterus, (GS).

Contrast media for <u>ultrasound</u>

- the <u>ultrasound</u> image is created by <u>ultrasound</u> energy reflected by different structures of the body: "echoes".
- An <u>ultrasound</u> contrast medium is therefore an echogenic substance which is introduced into a vessel or organ system in order to induce and increase <u>echogenicity</u> - increased ability to reflect <u>ultrasound</u> energy.

ULTRASOUND

- The extent to which sound is reflected by a tissue depends on the acoustic impedance of the tissue or the tissue components.
- The larger the difference in acoustic impedance between two tissue types, the larger the reflection of the <u>ultrasound</u> from the <u>interface</u> between those two tissues.
- No Contrast Agents are used on a regular basis for U/S but the use of microbubbles has potential

ULTRASOUND

- Such media may be injected intravenously and examples are
 - suspensions of solid particles, emulsions of fluid droplets, micro bubbles of pure gas, gas bubbles encapsulated in various structures or liquids that release micro bubbles.
 - Like other contrast media, <u>ultrasound</u> media should have low toxicity and fast excretion.

The biggest problem is preventing break down of the bubbles in the heart and the lungs.

Micro bubbles in blood vessels

- <u>Contrast enhanced US</u>
- 1 number of vessels
- Irregular, clustered
- Abnormal branching patterns
- Abnormal enhancement pattern
 - rapid uptake

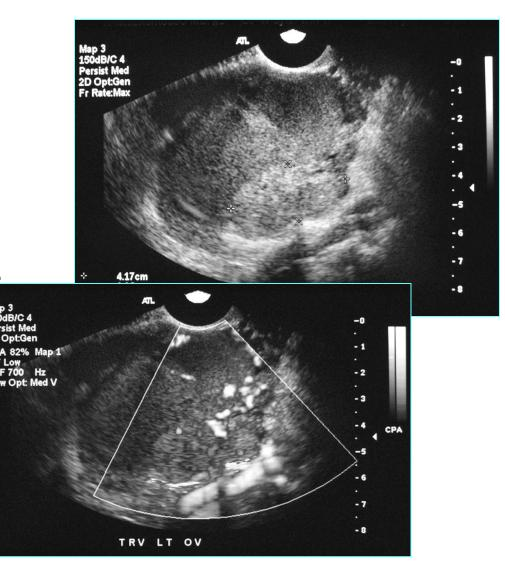

Ultrasound contrast cont.

Uterine cavity poorly visualised

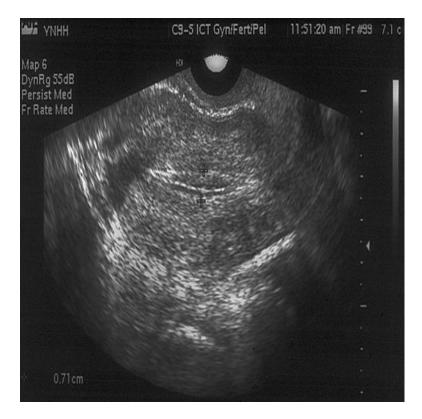

Fluid in the uterine cavity

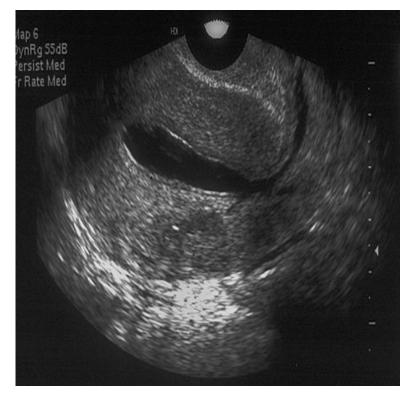

MRI and contrast agents

- Initially thought to be unnecessary due to MRI inherent 'soft tissue' contrast ad spatial resolution
- MRI contrast depends on multiple parameters
 - Spin density
 - T1, T2 Relaxation
 - Magnetic susceptibility
 - Diffusion- movements of bulk water molecules
 - Perfusion-tissue microcirculation or perfusion
- The contrast agent development is targeted at the above parameters

MRI CONTRAST AGENTS

- MRI contrast agents cause changes in local magnetic fields by inducing proton relaxation time shortening.
- According to their physical characteristics intravenous MRI contrast agents can be classified into the following two major groups.
 - a) Paramagnetic contrast agents

Shorten T1 relaxation time of the protons. Gadolinium, a rare-earth metal, is the most commonly used paramagnetic contrast agent. Gadolinium as a free ion is highly toxic, therefore stabile chelated

gadolinium compounds, which is generally regarded as safe, are used in medical imaging.

Apart from the gadolinium-containing contrast agents there are other, so-called organ- or tissue-specific contrast agents containing other metallic elements.

• b) Superparamagnetic contrast agents

reduce the T2 relaxation time of the protons in absorbing tissues.

MRI contrast agents

- Gadolinium Chelates have similar clinical properties as iodinated contrast
 - Gd has a molecular weight of 592.
 - Gd has 7 unpaired electrons. Shortens both T1 & T2 values. This effect is seen best on T1 weighted images.
 - Gd chelates circulates within the vascular system, do not cross the normal BBB and are excreted unchanged by the kidneys

Oral MRI contrast

- Two main groups
 - <u>Enhance T1 signal-</u> Gd and Mn Chelates, iron oxide salts
 - <u>Reduce T2 signal-</u> SPIO, barium sulphate, air, clay.
 - Natural products that contain high manganese like blueberry and green tea can also be used.
 - Perflubron has been used in pediatric GIT imaging.
 - It reduces the amount of protons in the body cavity making it appear darker on images.

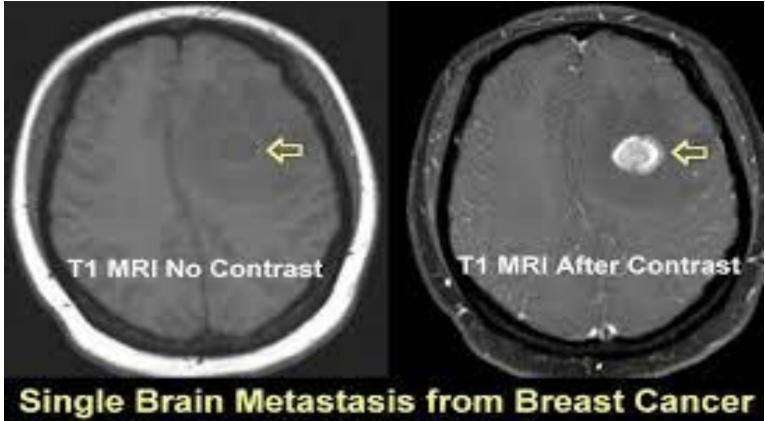

MRI with or without IV contrast

CONTRAST REACTIONS

MOST CONTRAST RELATED REACTIONS ARE RELATED TO IODINATED CONTRAST AGENTS. METHODS OF CATEGORIZING.

- There are two useful ways to approach contrast reactions.
- One is to categorize them according to their severity.
- This method has immediate clinical relevance when reactions occur and provides a framework for determining an appropriate course of treatment.
- The other approach is to analyze them according to the type of adverse reaction.
- This is important to understand the mechanisms of reaction

Incidence of Reactions

<u>Reaction</u>	HOCM	LOCM
Overall	5-8%	1-2%
H/O Allergy	10%	3-4%
Severe	.1%	.01%
Fatal	1/40k-170k	1/200k-300k

Types of Reactions

Anaphylactoid
Nonanaphylactoid
Delayed

Anaphylactoid Reactions

- Urticaria
- Facial/laryngeal edema
- Broncho spasm
- Circulatory collapse

Mri contrast react.

- Gadolinium MRI contrast agents have proved safer than the iodinated contrast agents.
- Anaphylactic reactions are rare, but might occur similarly to X-ray radiography and computed tomography.
- There is a risk of a rare but serious illness called nephrogenic systemic fibrosis, this is linked to the use of gadolinium-containing MRI contrast agents.
- Its pathophysiological background is unknown, renal impairment carries a risk of its development.
- For this reason MRI contrast is contraindicated in patients with GFR under 30 and in children under the age of one year.

Non anaphylactoid Reactions

- Nausea/vomiting
- Cardiac arrhythmia
- Pulmonary edema
- Seizure
- Renal failure

Delayed Reactions

- •Fever, chills
- Rash, flushing, pruritis
- Arthralgias
- Nausea, vomiting
- Headache

Risk Factors and Precautions

- <u>Risks</u>
 - Allergy
 - Renal failure
 - Other
- Precautions
 - Premedication
 - Hydration
 - Dose limitation

Renal Risk

Elevated creatinine, especially with diabetes, or paraproteinemia such as myeloma

- Hydration
- Limit dose
- Consider premedication

Allergic Risk

Patients with hx of major allergy, asthma- pre medication recommended

- 50 mg prednisone PO 13, 7, and 1 hr prior
- 50 mg Benadryl PO/IM 1 hour prior
- If urgent: 200mg hydrocortisone IV q 4 hrs
 - Consider ephedrine (NOT if HTN, angina, arrhythmia)
 - At least 6 hours from first dose

Metformin

Risk of lactic acidosis

- Discontinue for 48 hrs after contrast
- Check creatinine before resuming
- If Metformin+CRI+IVC

50% mortality

Cardiac Risk

- Angina/CHF with minor exertion
- Aortic stenosis
- Primary pulmonary hypertension
- Severe cardiomyopathy

Limit dose

Other Risks

- Pregnancy: category B
- Breast-feeding:
 - Package insert: may substitute with bottle for 24 hrs, not necessary
 - 1% excreted in milk, of which 2% absorbed by baby

Other Risks

Pheochromocytoma

Sickle cell disease

Untreated hyperthyroid

Myasthenia gravis

Hypertensive crisis*

Sickle cell crisis

Thyroid storm

Exacerbation*

Interleukin-2 therapy

Delayed reaction

*Doubtful risk with nonionic agents

MANANGEMENT

 Being aware of manangent of these acute reactions is a duty of all the medical team in the Imaging department.

Acute Reactions

- ALWAYS
 - ABC's
 - Vitals
 - Physical exam
- OFTEN
 - Oxygen 10L/min
 - IV Fluids: NS or Ringer's

Urticaria

- OBSERVE
- Listen to lungs
- Benadryl 25-50mg PO/IM/IV
- Zantac 50mg PO or slowly IV
- Epi SC (1:1000) .1-.3ml = .1-.3mg

Laryngeal Edema

- EPINEPHRINE IV slow, 1.0ml*
 - May repeat up to 1mg*
- O2 10L/min via mask*
- NO BRONCHDILATORS

*Consider calling code

Bronchospasm

- •02 10L/min
- Monitor: ECG, O2 sat, BP
- •ALBUTEROL INHALER
- •Epinephrine SC .1-.3ml*
- •Epinephrine IV 1.0 ml, may repeat*

Hypotension with Bradycardia (Vagal Reaction)

- -Legs elevated, Monitor vital signs
- -02 10L/min
- -Ringer's lactate or normal saline
- ATROPINE .6-1.0mg IV slow, repeat to .04mg/kg

Hypotension with Tachycardia

- Legs elevated > 60 degrees, head down
- Monitor ECG, O2 sat, BP
- 02 10L/min
- Ringer's lactate or normal saline
- Epinephrine IV 1.0ml slowly, up to1mg
- DOPAMINE 1600 ug/ml: 2-5 ug/kg/min IV
- Consider ICU transfer

Contrast-Induced Nephrotoxicity

- Usually asymptomatic: creatinine peaks 3-5 days, in severe oliguric renal failure: peaks 5-10 days
- Incidence:
 - 7-8% arterial injections
 - 2-5% venous injections
 - ~0% venous injections if no risk factors

Air Embolism

- Clinically silent air embolism not uncommon: air bubbles in the thoracic veins, MPA or RV
- Significant air embolism potentially fatal but extremely rare
- Symptoms: air hunger, dyspnea, cough, pulmonary edema, tachycardia, HTN, wheezing
- Treatment: 100% O2, LLD, hyperbaric O2, CPR if arrest occurs

TAKE HOME POINTS

- Legally contrast medium is a pharmaceutical drug; therefore it has contraindications and might have side effects.
- Barium sulphate, an insoluble oral radiocontrast, is contraindicated in suspected bowel perforation and in patients at risk for aspiration.
- Kidney function has to be checked prior to intravenous contrast administration.
- In hyperthyroidism the thyroid function has to be checked before a iodinated contrast study.
- It has been recommended that all drugs which are excreted by the kidney be stopped temporarily before intravascular administration of contrast media.

