



INTRODUCTION TO ORAL HEALTH

MBCHB 6

02nd February 2021

DR. AW. NJIRU



Purpose



To provide the learner with

- *knowledge* of **common diseases** of the oral cavity
- *basic skills* for **examination** of the oral cavity and
- *Basic skills* for **promotion** of good oral health







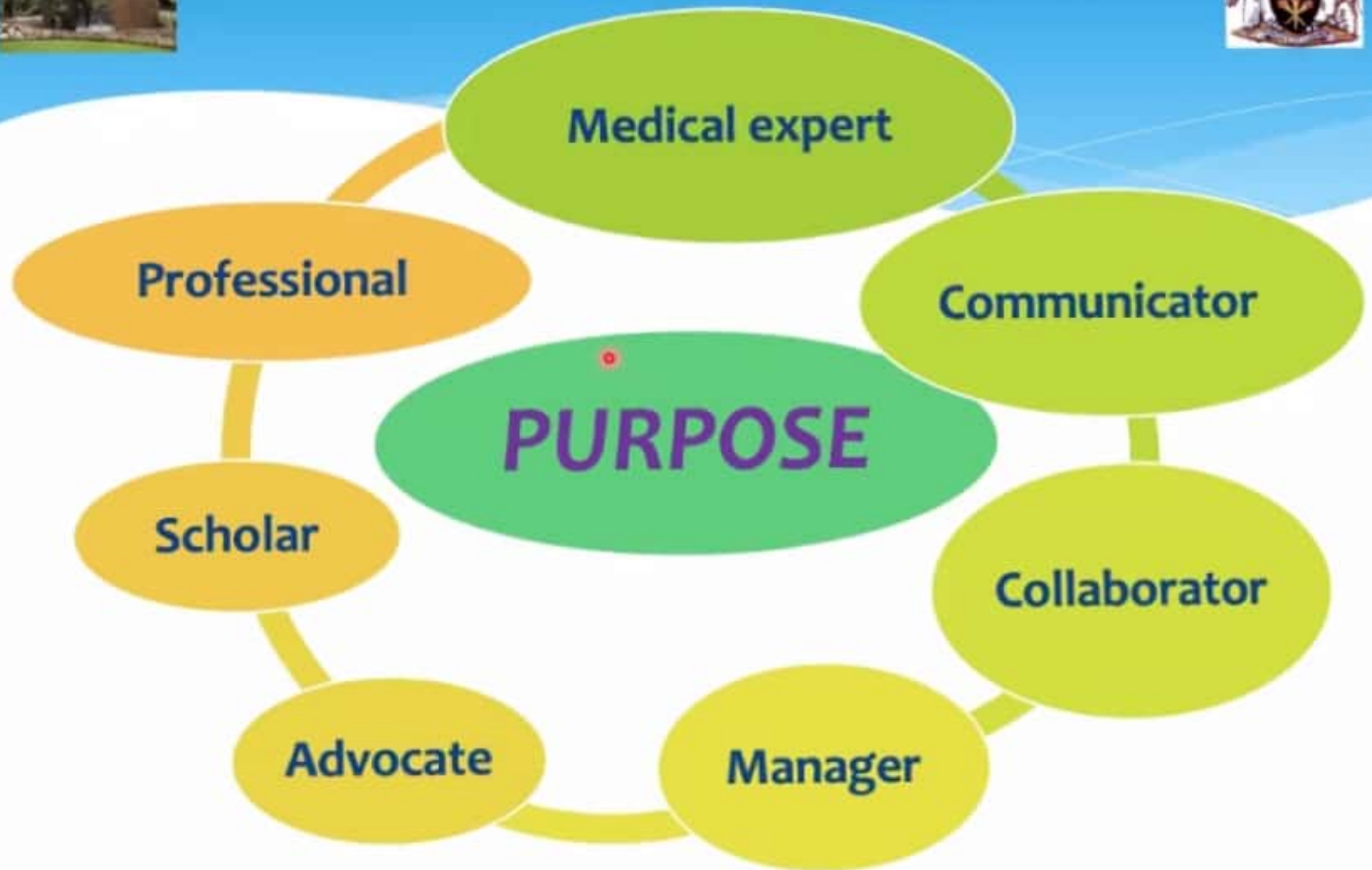

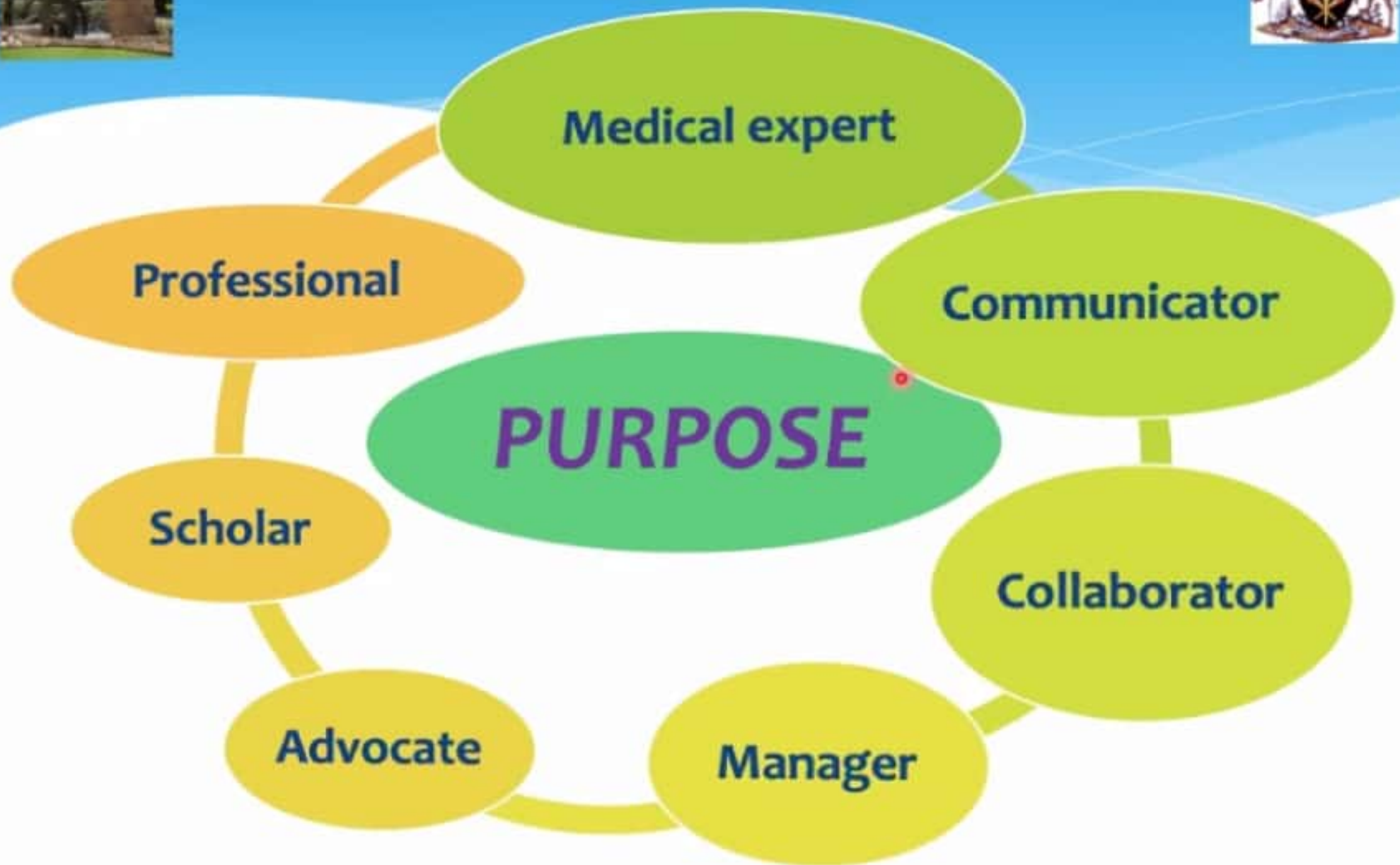

Expected Learning Outcomes





Expected Learning Outcomes



By the end of the course, you should be able to:

1. Describe **common diseases** of the oral cavity



Expected Learning Outcomes



By the end of the course, you should be able to:

1. Describe **common diseases** of the oral cavity
2. Perform a basic **examination** of the oral cavity



Expected Learning Outcomes



By the end of the course, you should be able to:

1. Describe **common diseases** of the oral cavity
2. Perform a basic **examination** of the oral cavity
3. Diagnose and manage **medical conditions** manifesting in the oral cavity



Expected Learning Outcomes



By the end of the course, you should be able to:

1. Describe **common diseases** of the oral cavity
2. Perform a basic **examination** of the oral cavity
3. Diagnose and manage **medical conditions** manifesting in the oral cavity
4. Appropriately **refer** for dental care



Expected Learning Outcomes



By the end of the course, you should be able to:

1. Describe **common diseases** of the oral cavity
2. Perform a basic **examination** of the oral cavity
3. Diagnose and manage **medical conditions** manifesting in the oral cavity
4. Appropriately **refer** for dental care
5. **Promote** good oral health



Competencies



1. History taking
2. Basic examination of the oral cavity
3. Diagnosis of common health problems in the oral cavity



Scope



- Orofacial anatomy and mastication
- **Craniofacial trauma**
- **Prosthetic dentistry:** Prosthetic materials and applications
- **Conservative dentistry:** Common dental hard tissue diseases, caries, teeth discolouration diseases of pulp
- Bridges and implants
- **Paediatric dentistry and Orthodontic:** Growth and development of teeth
- Common paediatric dental conditions







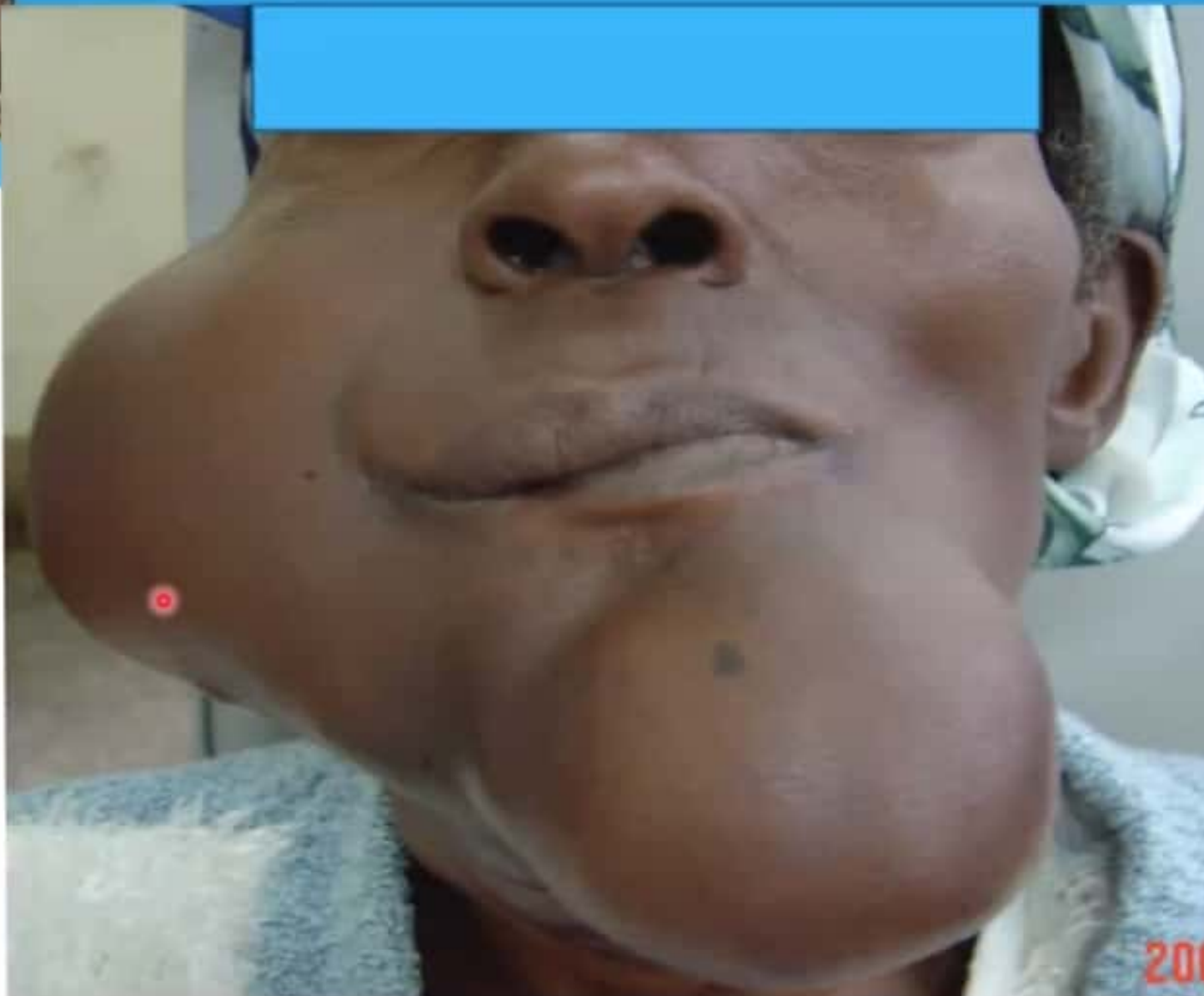

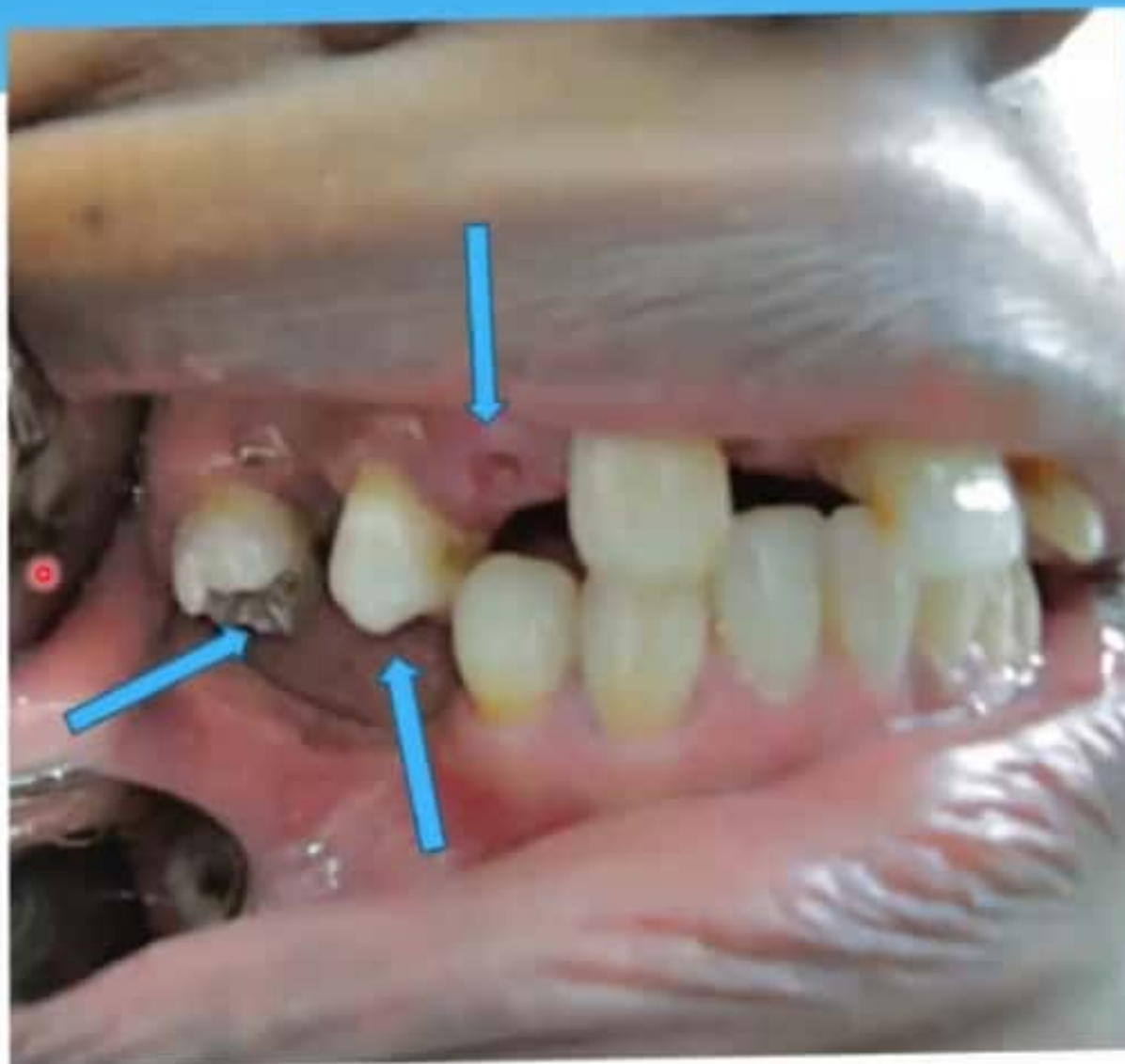

Fluorosis vs. Caries

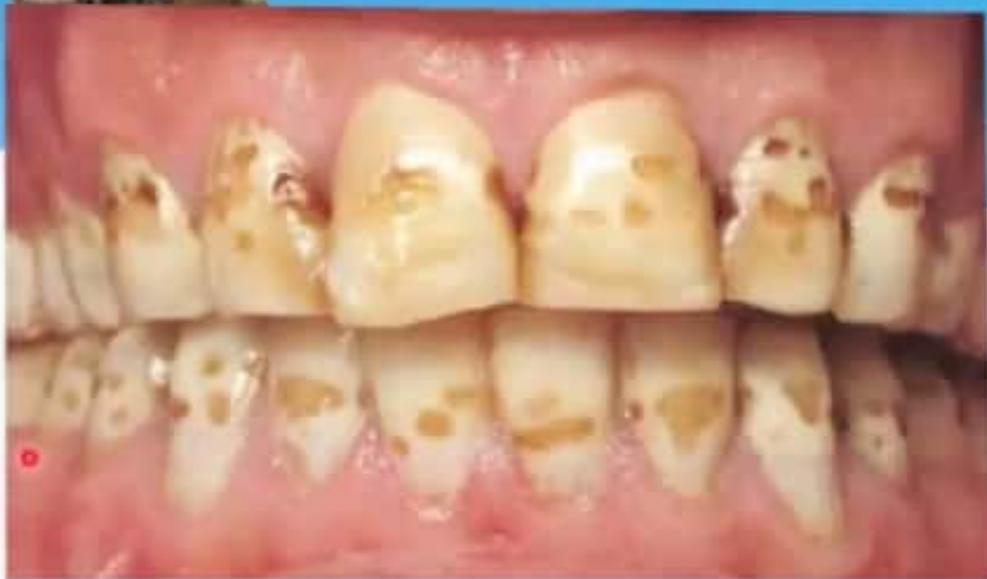

Fluorosis vs. Caries

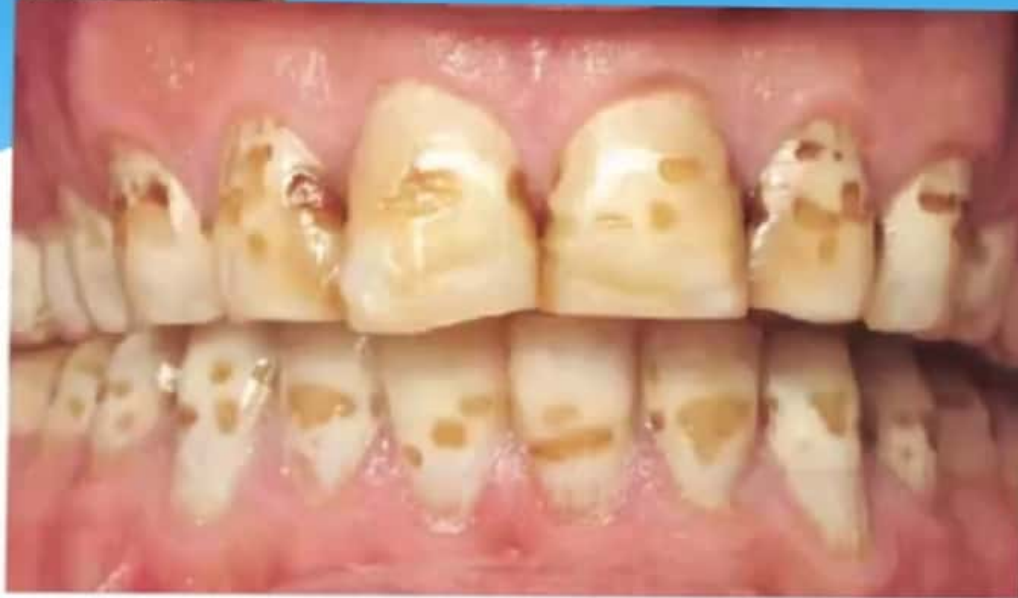

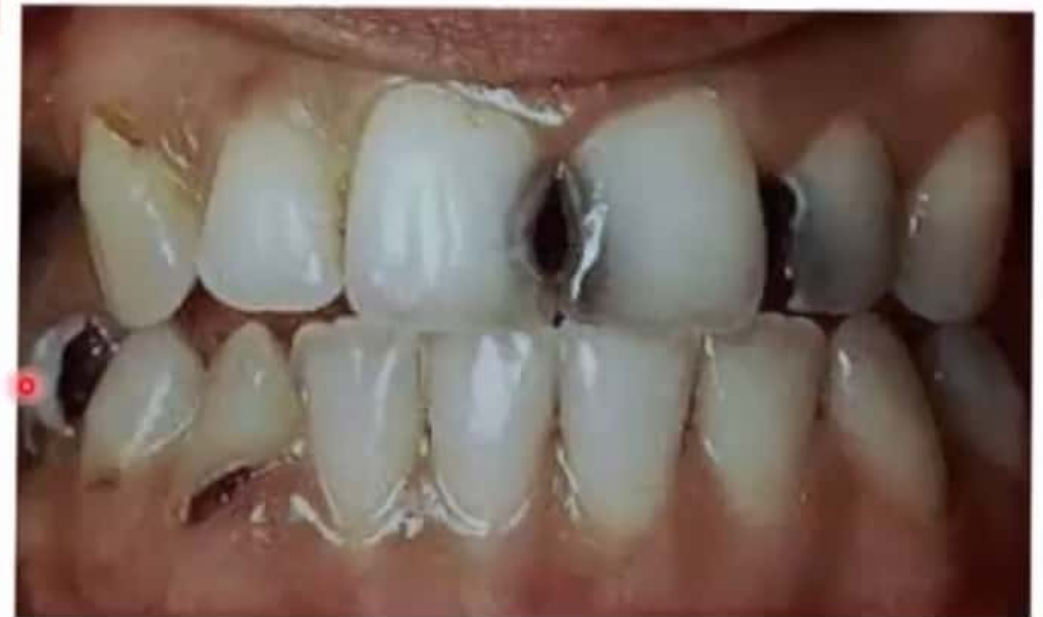

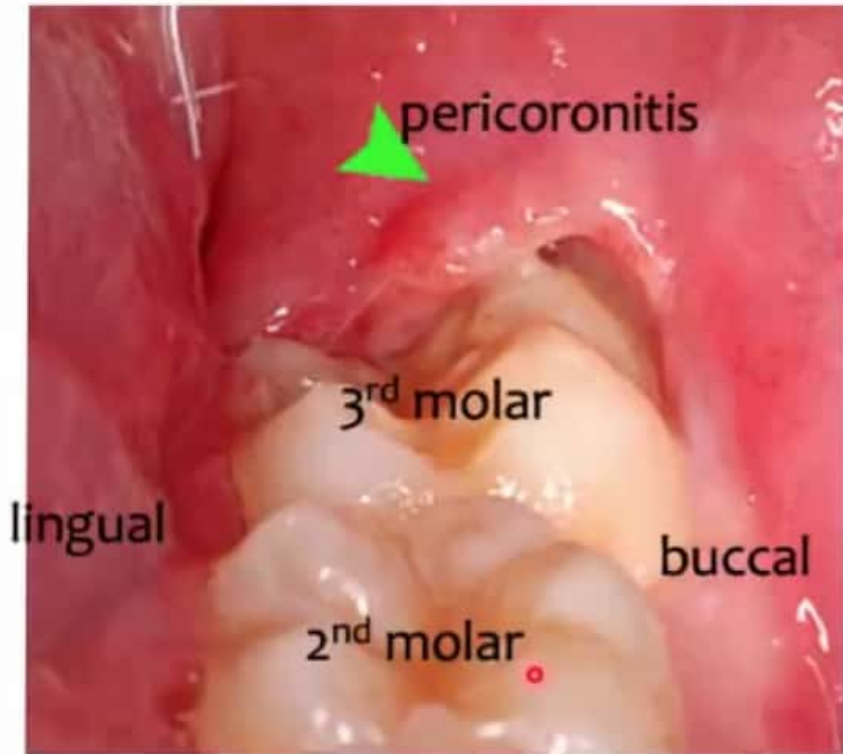

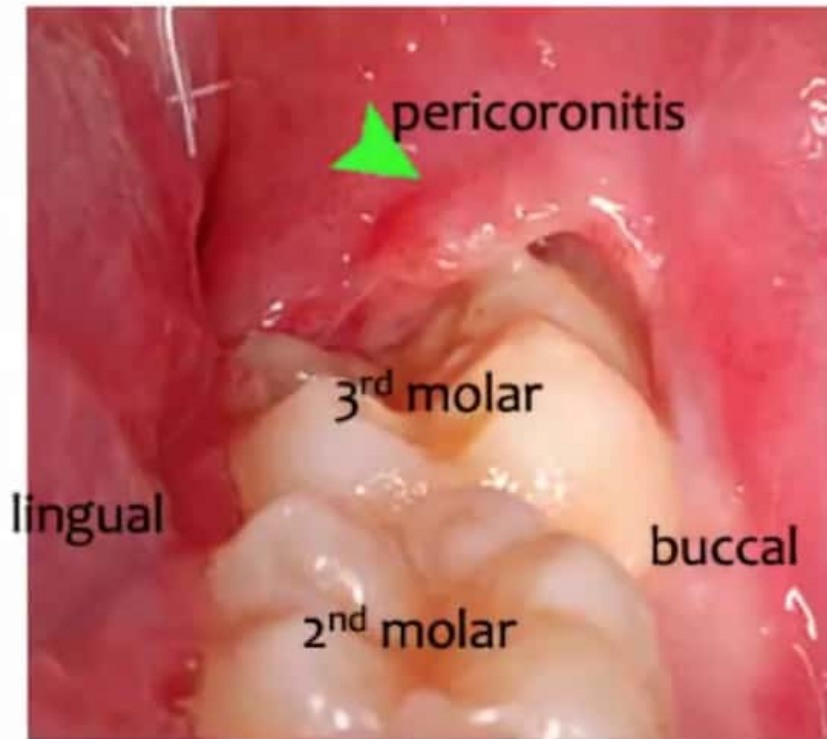

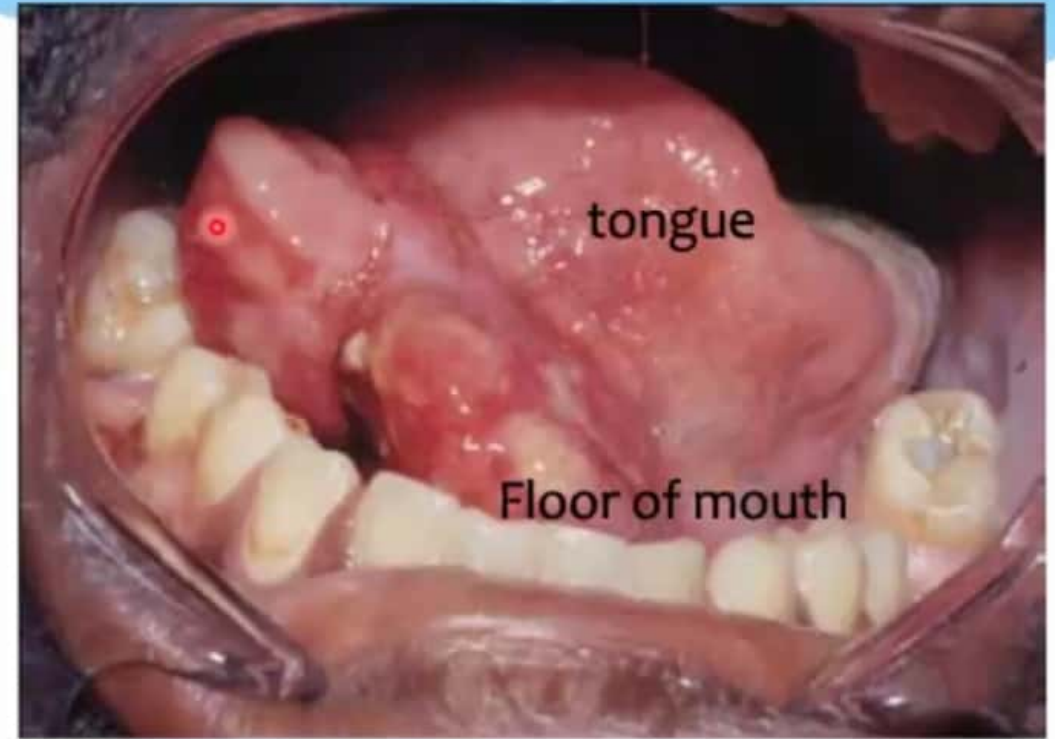

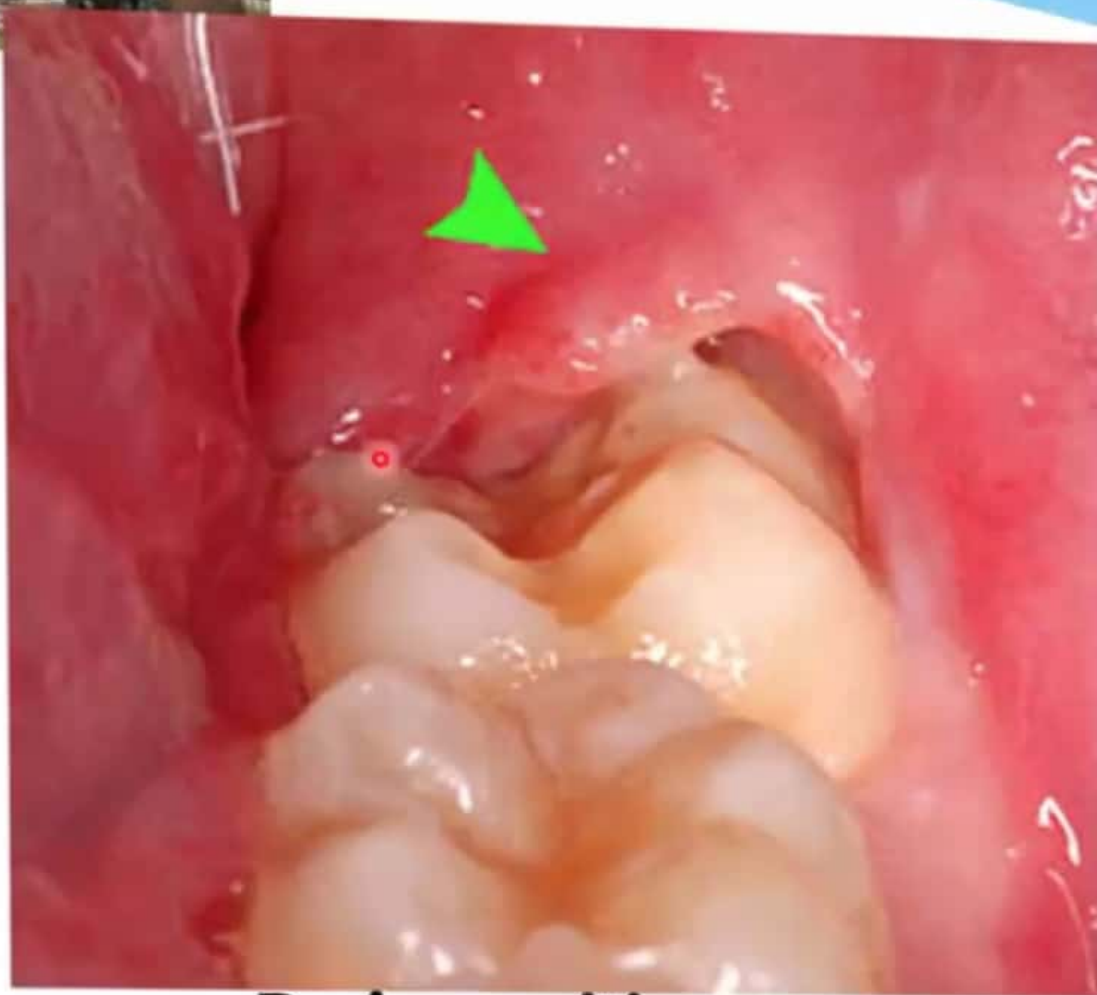

Pericoronitis



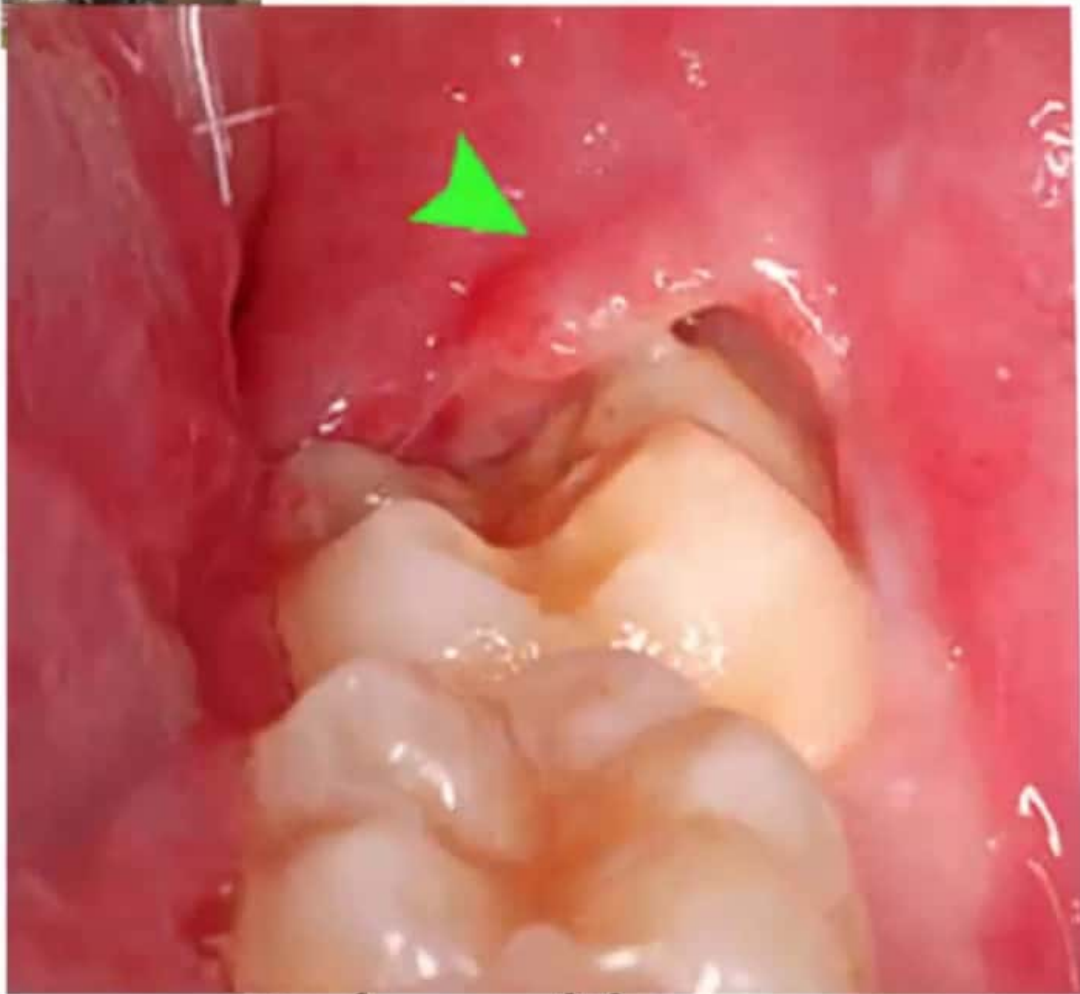

Pericoronitis



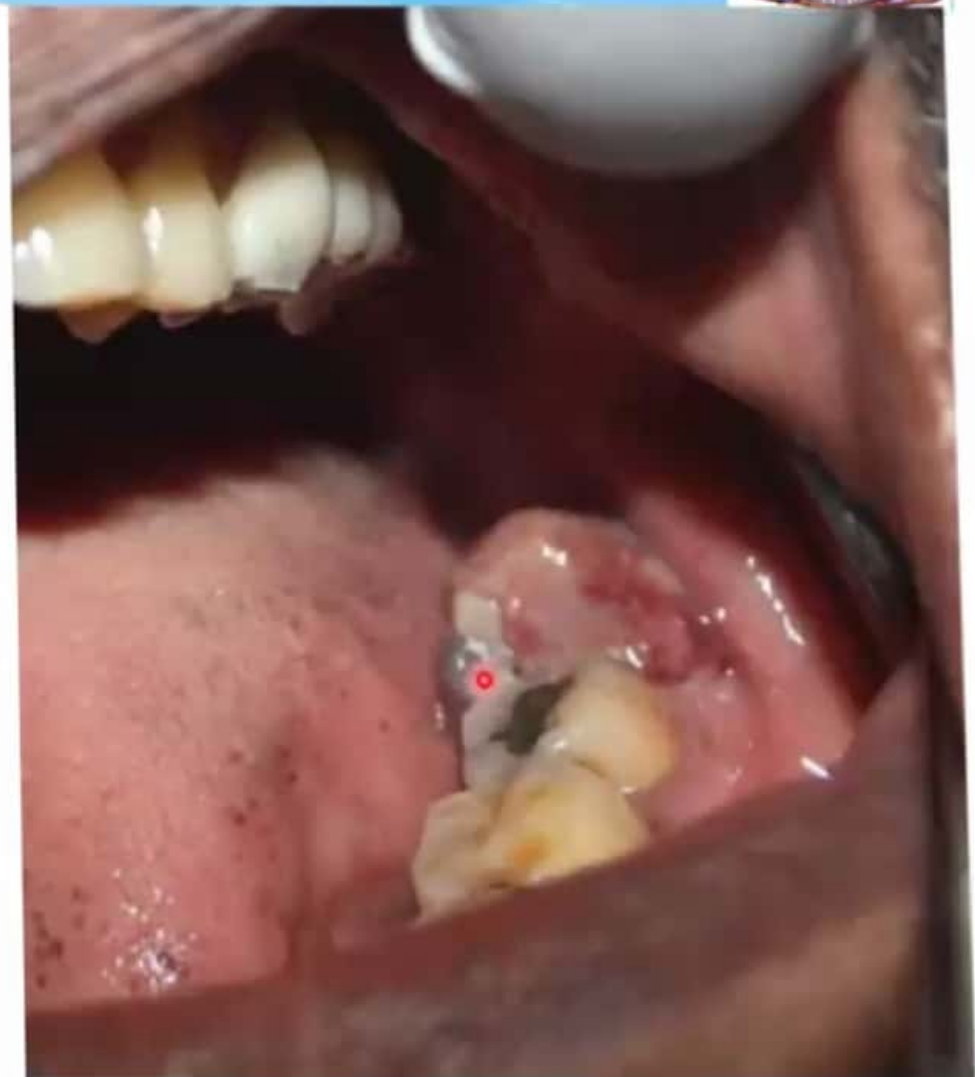

Intraoral Non-Hodgkin's Lymphoma





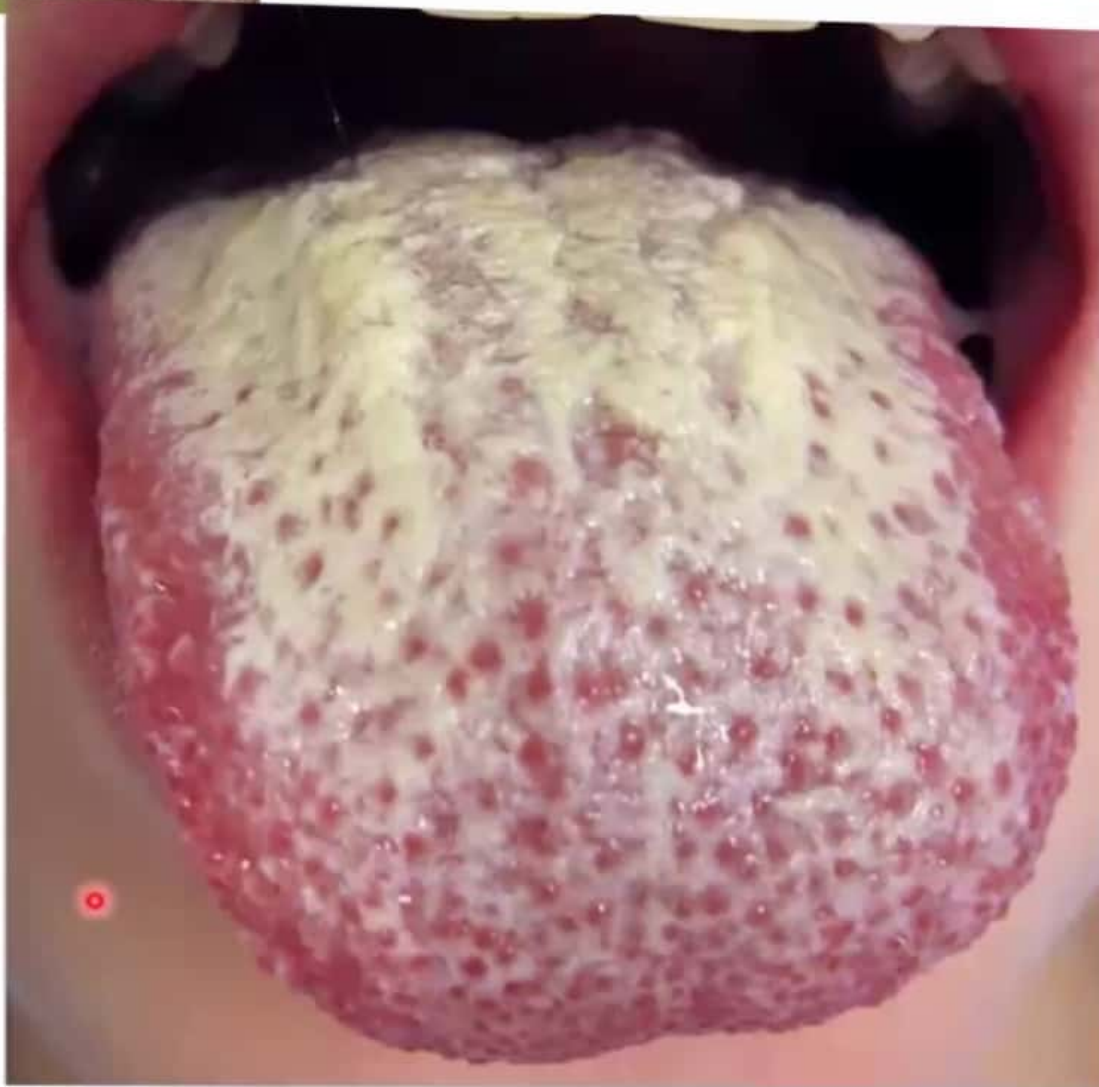

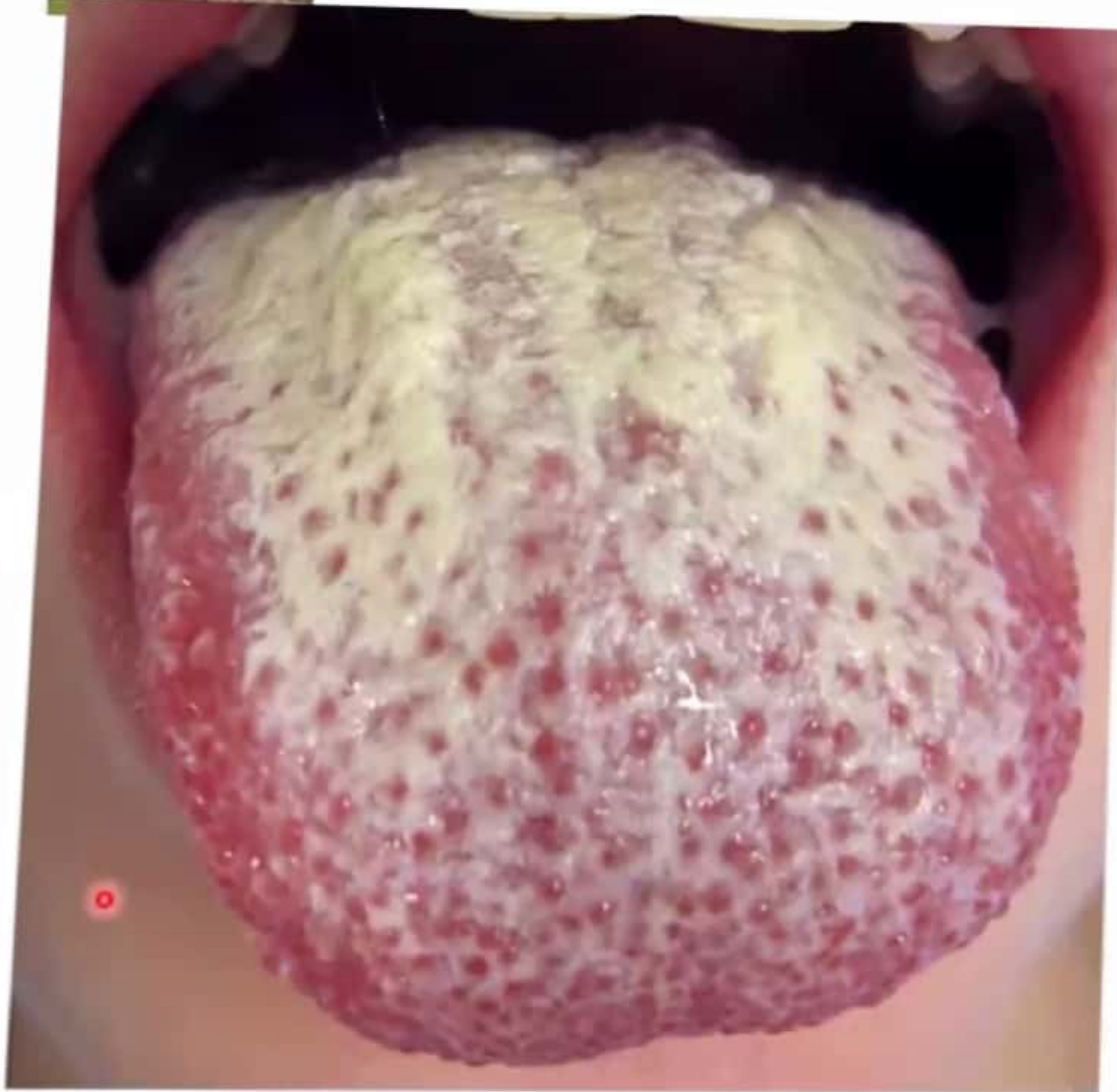

Poor oral hygiene

Candidiasis

Hairy Leukoplakia



Pseudomembraneous Candidiasis in pt with HIV





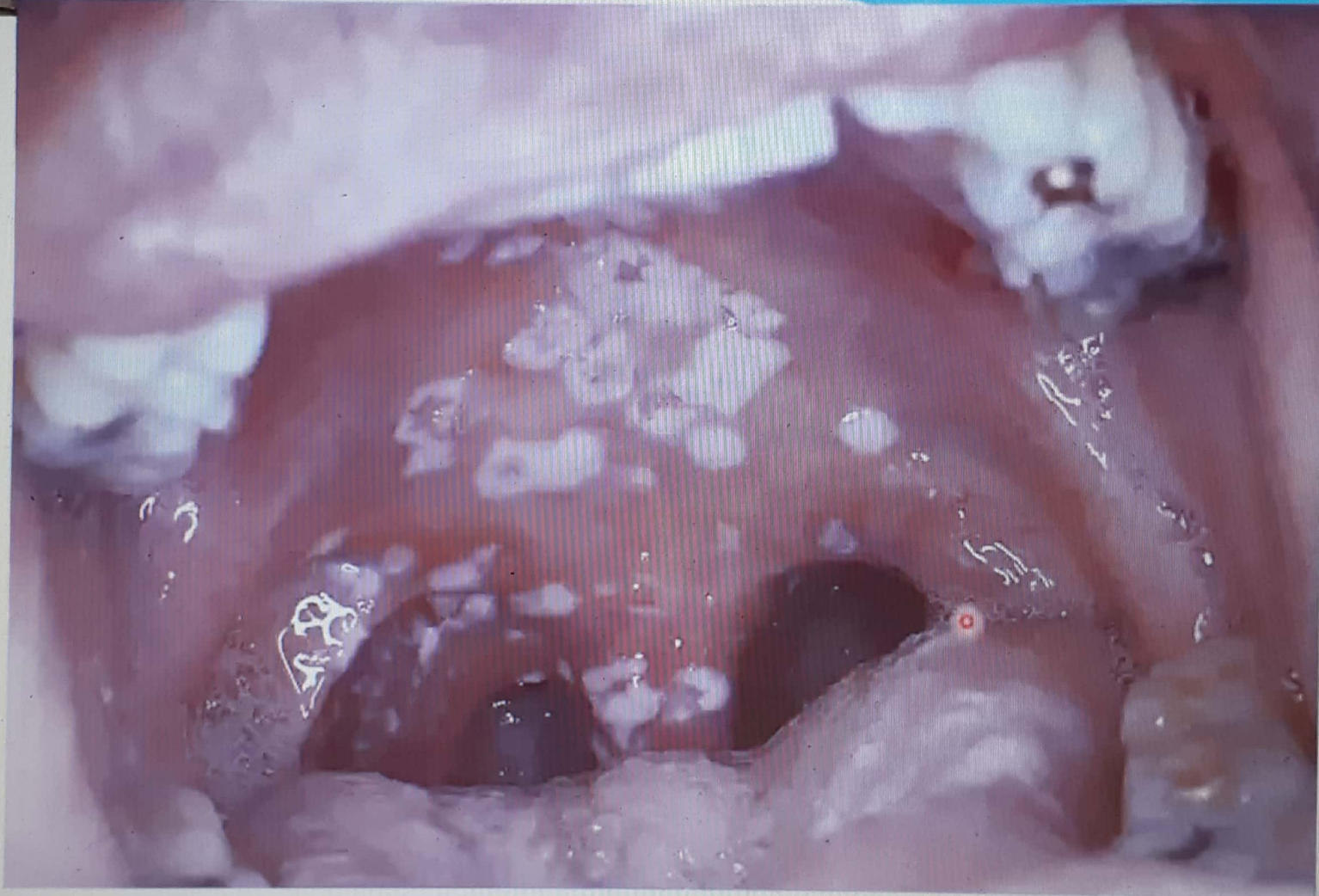

Pseudomembraneous Candidiasis in pt with HIV



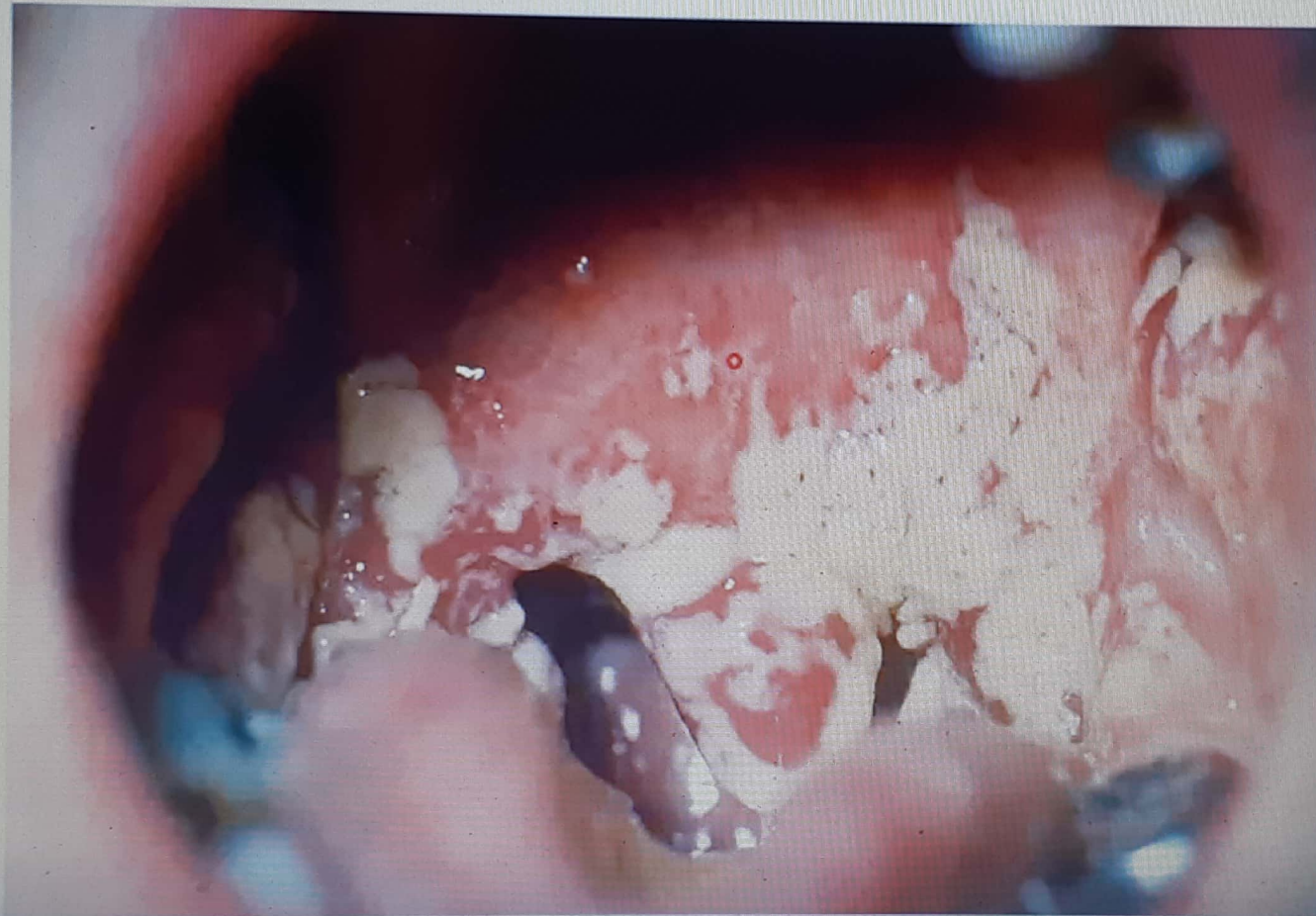

1. Epulis associated with retained root 12
2. Granuloma associated with upper central region





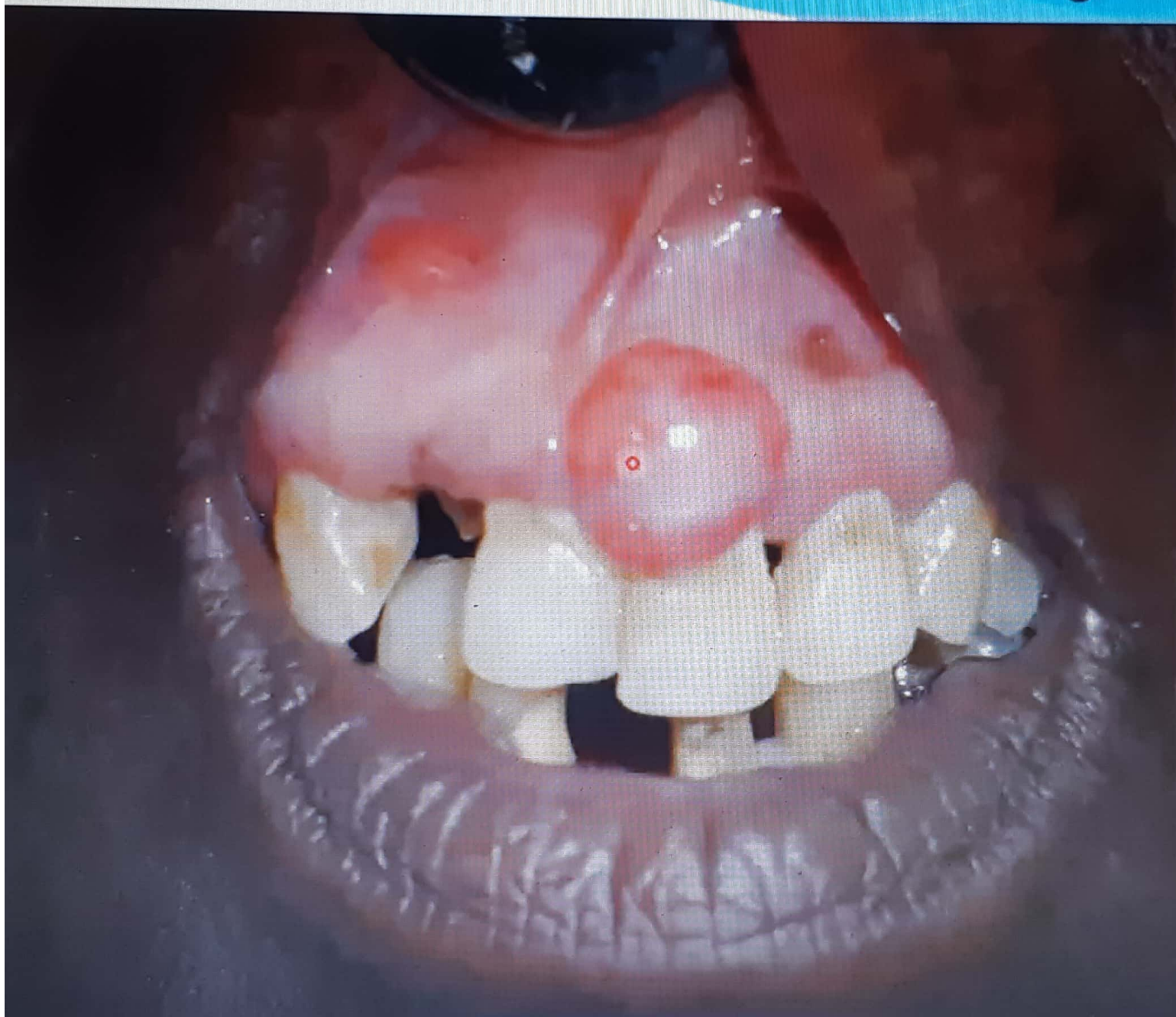

1. Epulis associated with retained root 12
2. Granuloma associated with upper central region

